

LIVING CELL THERAPY

CASE 1

PRE-APPLICATION

72-year-old female with submetatarsal ulcer



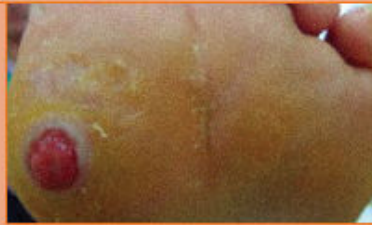

APPLICATION

Apligraf® secured with Steri-Strips™



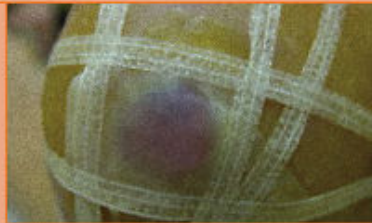

MONTH 5

Post-application: Thin layer of epithelium



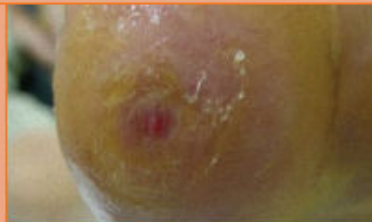

MONTH 8

100% closure



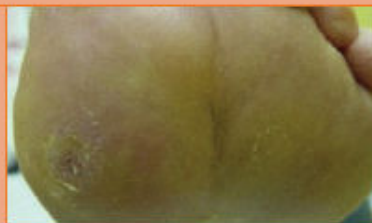

CASE 2

PRE-APPLICATION

65-year-old male with plantar foot ulcer of >3 months duration, prior to debridement



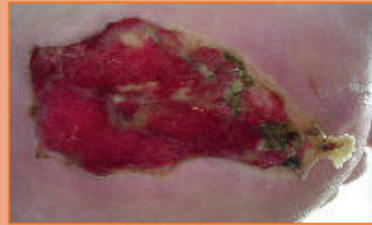

WEEK 1

Post-application: Granulation tissue with yellowish-white gelatinous appearance



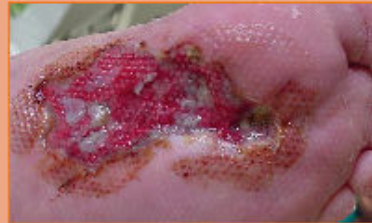

WEEK 10

Significant wound contracture with continued granulation tissue



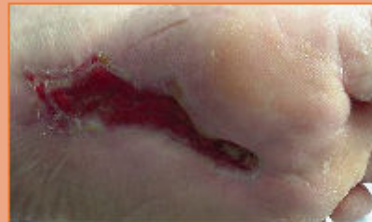

WEEK 23

100% closure

