

LIVING CELL THERAPY

CASE 1

PRE-APPLICATION

88-year-old female with > 20-year history of ulcer



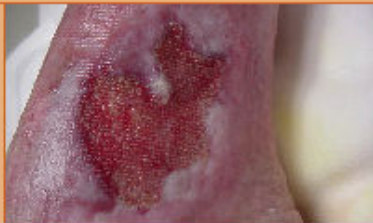

WEEK 2

Post-application: Yellowish-white gelatinous appearance



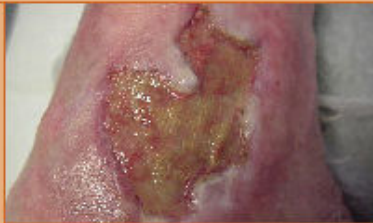

MONTH 5

Significant reduction in ulcer size with good epithelialization; additional Apligraf applied



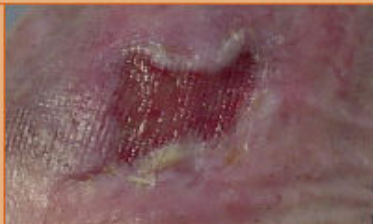

MONTH 8

100% closure



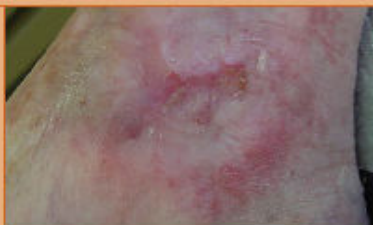

CASE 2

PRE-APPLICATION

55-year-old female with VLU of > 2 months' duration



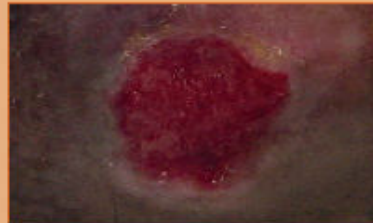

WEEK 1

Post-application: Yellowish-white gelatinous appearance



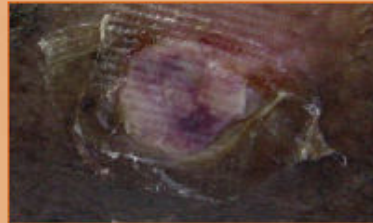

WEEK 3

Ulcer filling with granulation; epithelium advancing from edges



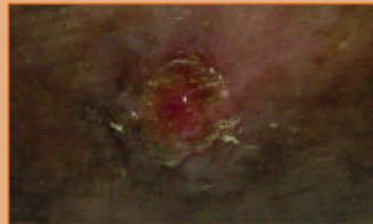

WEEK 5

100% closure

